Original Research Article

DOI: http://dx.doi.org/10.18203/issn.2454-5929.ijohns20183692

Squamous cell carcinoma of maxillary sinus: a comparison of clinicoradiological staging with pre-operative staging

C. P. Sudheer¹, T. Dinesh Singh²*

Department of ENT, ¹MNR Medical College and Hospital, Sangareddy, ²Mallareddy institute of medical sciences, Suraram, Hyderabad, Telangana, India

Received: 18 April 2018 Revised: 28 May 2018 Accepted: 29 May 2018

*Correspondence: Dr. T. Dinesh Singh,

E-mail: dineshsinghent@yahoo.co.in

Copyright: © the author(s), publisher and licensee Medip Academy. This is an open-access article distributed under the terms of the Creative Commons Attribution Non-Commercial License, which permits unrestricted non-commercial use, distribution, and reproduction in any medium, provided the original work is properly cited.

ABSTRACT

Background: The nasal cavity and paranasal sinuses are the site of origin of more complex, histologically diverse group of tumors which include neoplasms derived from mucosal epithelium, seromucinous glands and haematolymphoid cells. This study aimed to assess the incidence and prognosis of maxillary sinus malignancy.

Methods: A total 25 (16 males, 09 females) malignancy cases between age group 11-70 years. All the cases were undergone with detailed clinical examination. The TNM staging system was followed to detect and standardize the disease stage. CT scan was used to identify the growth and extent of tumor.

Results: Majority cases were between the age group 41-50 years (40%). Epistaxis was the commonest clinical symptom in 72% cases followed by nasal obstruction (68%), oral related symptoms (56%), oedema in cheeks (44%) and auditory disturbances in 16% cases. The TNM Staging system showed that 76% cases had T3 lesions, 16% had T4 lesions and 8% had T2 lesions. Nasal symptoms are commonly associated with malignancies and were belongs to T3 stage and few under T4.

Conclusions: Maxillary sinus malignancy is an aggressive tumor normally diagnosed at the advanced stage, with minimal prognosis and reduced survival rate. Surgery in combination with radiotherapy followed by chemotherapy remains the best treatment modality.

Keywords: Paranasal air sinus, Maxillary sinus malignancy, Clinical staging, Radiological staging, prognosis

INTRODUCTION

Nasal cavity and paranasal air sinus malignancies are uncommon, which accounts less than one percent of all human malignancies and 3% in malignancies to head neck region, being the maxillary sinus the most frequent origin of primary malignant tumors of the paranasal sinuses. The incidence of Paranasal sinus malignancies occurs twice as of in males as in females and are of the diagnosed in patients 50-70 years of age. Paranasal sinus malignancies are asymptomatic in early stages, but difficult in advances stages and generally detected in an advanced state, in 90% of all cases at stages T3/T4.

Environmental factors such as industrial pollutants, dust, smoke and adhesives are leading causes for development of disease.⁶

Squamous cell carcinoma is the most frequent histological type and more than 75% paranasal sinus malignancies are epithelial in origin. Paranasal sinus malignancies have a poor prognosis and are often difficult to treat. Due to its close proximity to vital structures of head, neck regions, complete surgical resection of paranasal tumors is a challenging task to the surgeons.

With the above facts, the present study was designed to assess the incidence of symptoms, prognosis and comparison of clinical and radiological staging with the postoperative staging of maxillary sinus malignancies.

METHODS

The present study was conducted in the Department of E.N.T., Mallareddy Medical College, Hyderabad, during June 2016 to December 2017. A total 25 patients attending the out-patient department presenting with signs and symptoms of malignant tumor of maxillary sinus were recruited for further screening.

Cases histologically conformed with squamous cell carcinoma of maxillary sinus were included and cases with benign tumors of the head and neck, secondary involvement of the paranasal air sinuses by tumors of distant area, tumors arising from the major salivary gland and nasopharyngeal lesions were excluded from the study. Tumors were classified as per International union for cancer control (UICC) classification.

All the cases were undergone with detailed clinical examination i.e. presence of intra nasal mass, examination of maxillary teeth, alveolar sulcus, and visualization of nasopharynx and then subjected to diagnostic nasal endoscopy and CT scan. In CT scan, attenuation values in the range 30-90 HU were considered positive for growth and their extent noted. The TNM staging system was followed to detect and standardize the disease stage.

Cases were reported to regular follow up at end of 6months, 12 months and 18 months. Follow up data was extracted in to Microsoft excel sheet to compare peroperative values with clinical and radiological findings.

RESULTS

A total 25 cases, i.e. 16 males, 09 females were between age group 11-70 years were included. Majority cases were between age group 41-50 years (40%), followed by 51-60 years (28%) (Figure 1).

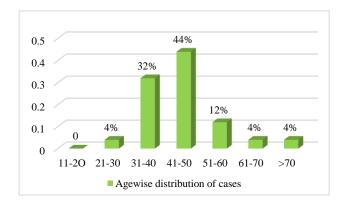

Figure 1: Age wise distribution of cases.

Table 1: Common clinical symptoms noted at the time of clinical examination of cases.

Clinical armatama	Total number of cases			
Clinical symptoms	Number	Percentage (%)		
Epistaxis	18	72		
Nasal Obstruction	17	68		
Oral related	14	56		
Auditory disturbance	04	16		
oedema on cheeks	11	44		

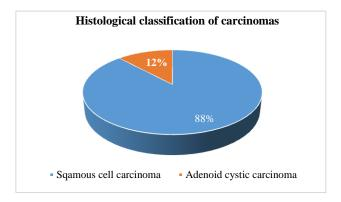

Figure 2: Histological classification of maxillary sinus malignancy.

In the view of clinical symptoms, epistaxis is more prevalent in 72% cases, followed by Nasal obstruction in 68% cases, oral related clinical symptoms in 56% cases, swelling of cheeks in 44% cases and auditory disturbances in 16% cases (Table 2). Histologically, Squamous cell carcinoma was seen in 88% cases and adenoid cystic carcinoma in 12% cases (Figure 2).

Table 2: Determination of stage of the disease by TNM Staging system in related to signs and symptoms.

Signs and symptoms	T1	T2	Т3	T4	
Orbital	NIL	NIL	10	05	
Nasal	NIL	03	15	11	
Oral	NIL	04	10	07	
Facial	NIL	NI	11	04	
Other neurological	NIL	NI	01	02	

Based on Broder's grading system, in this study, 72% cases had well differentiated squamous cell carcinoma, followed by moderately differentiated in 12% cases, poorly and undifferentiated in 16% cases. Bony erosion with soft tissue accumulation was seen in 92% cases by CT scan. Determining the stage of disease by the TNM Staging system showed that 76% cases had T3 lesions, 16% had T4 lesions and 8% had T2 lesions. None of the cases had T1 lesions.

Postoperatively, patients were followed up to 18 months. According to clinical staging, total cases of T2 stage were survived up to 18 months. In T3 staging, 12 cases were

surviving at first 6 months follow up, 11 survived for 12 months follow up and 10 survived for 18 months follow up. In T4 staging, 05 cases were surviving at first 6

months follow up, 05 survived for 12 months follow up and 03 survived for 18 months follow up.

Table 3: Correlation between pre-operative staging with clinical and radiological staging in cases.

Preoperative stage	Clinical Stage				Radiolo	Radiological stage			
	T1	T2	Т3	T4	T1	T2	Т3	T4	
T1	Nil	Nil	Nil	Nil	Nil	Nil	Nil	Nil	
T2	Nil	03	Nil	Nil	Nil	04	Nil	Nil	
T3	Nil	01	11	Nil	Nil	01	09	Nil	
T4	Nil	Nil	05	05	Nil	Nil	05	06	
Total	25				25				

DISCUSSION

Cancers to the nasal cavity and paranasal air sinus is infrequent, accounting less than 1% of total human malignancies and only 3% of those occurring in the head and neck region. This study focused on maxillary sinus malignancy, which accounts less than 2% of malignancies in ear, nose and throat. A total 25 malignancy cases were recruited between 11-70 years of age.

In majority cases, epistaxis was the commonest clinical symptom in 72% cases followed by Nasal obstruction (68%), oral related symptoms (56%), oedema in cheeks (44%) and auditory disturbances in 16% cases. Fasunla et al, found that epistaxis and swelling of the face as the first and fourth common clinical symptoms. But works by Bush, et al, Gao, et al found auditory disturbance was a rare clinical symptom associated with maxillary carcinoma. Based on Broder's grading system, in this study, 72% cases had well differentiated squamous cell carcinoma, followed by moderately differentiated in 12% cases, poorly and undifferentiated in 16% cases.

In this study, nasal symptoms are commonly associated symptom with maxillary tumors. Dominant number of cases with nasal symptoms were belongs to T3 stage and few under T4. Cases with oral symptoms come under T3 and T4 due to involvement of Hard palate and the floor of maxilla. The Correlation between pre-operative staging with clinical and radiological staging correlates well with T2 and T3 tumor.

Postoperatively, patients were followed up to 18 months. According to clinical staging, total cases of T2 stage were survived up to 18 months. In T3 staging, 12 cases were surviving at first 6 months follow up, 11 survived for 12 months follow up and 10 survived for 18 months follow up. In T4 staging, 05 cases were surviving at first 6 months follow up, 05 survived for 12 months follow up and 03 survived for 18 months follow up. Study by Tiwar, et al, stated post operative and post operative radiotherapy survival rate was 64%. ¹²

CONCLUSION

Maxillary sinus squamous cell carcinoma is an aggressive tumor normally diagnosed at the advanced stage and most patients present an unfavorable prognosis and reduced survival rate. Nasal related clinical symptoms are common and belong to the T3 stage. Surgery in combination with radiotherapy followed by chemotherapy remains the best treatment modality.

Funding: No funding sources Conflict of interest: None declared

Ethical approval: The study was approved by the

Institutional Ethics Committee

REFERENCES

- 1. Grant RN, Silverberg E. Cancer Statistics 1970. American Cancer Society, New York, 1970.
- 2. Kreppel M, Danscheid S, Scheer M, Lüers JC, Eich HT, Zöller JE, et al. Neoadjuvant chemoradiation in squamous cell carcinoma of the maxillary sinus: a 26-year experience. Chemother Res Pract. 2012.
- 3. Carrau RL, Myers EN, Johnson JT. Paranasal sinus carcinoma diagnosis, treatment, and prognosis. Oncology. 1992;6:43-50.
- Vulpe H, Giuliani M, Goldstein D, Perez-Ordonez B, Dawson LA, Hope A. Long term control of a maxillary sinus mucoepidermoid carcinoma with low dose radiation therapy: a case report. Radiat Oncol. 2013;29:251.
- 5. Nishimura Y, Hattori M, Ohbu M, Kobayashi M, Konishi H, Miyazaki H, et al. Utility of intraoral washing cytology as a diagnostic technique in maxillary sinus carcinoma with oral invasion. Cytopathology. 2013;24:67-9.
- Kuijpens JH, Louwman MW, Peters R, Janssens GO, Burdorf AL, Coebergh JW. Trends in sinonasal cancer in The Netherlands: more squamous cell cancer, less adenocarcinoma. A population-based study 1973–2009. Eur J Cancer. 2012;48:2369–74.
- 7. Youlden DR, Cramb SM, Peters S, Porceddu SV, Møller H, Fritschi L, et al. International comparisons of the incidence and mortality of sinonasal cancer. Cancer Epidemiol. 2013;37:770-9.

- 8. Sakashita T, Homma A, Hatakeyama H, Kano S, Mizumachi T, Furusawa J, et al. Salvage operations for patients with persistent or recurrent cancer of the maxillary sinus after super selective intra-arterial infusion of cisplatin with concurrent radiotherapy. Br J Oral Maxillofac Surg. 2014;52:323-8.
- 9. Bush SE, Bagshaw MA. Carcinoma of the paranasal sinuses. Cancer. 1982;50:154-8.
- 10. Gao N, Li Y, Li LJ, Wen YM. Clinical analysis of head and neck cancer cases in south-west China 1953 2002. J Int Med Res. 2009;37:189-97.
- 11. Chukuezi AB, Nwosu JN. Pattern of Nasal and Paranasal Sinus Tumours in Owerri, Nigeria. Research J Med Sci. 2010;4:11-4.
- 12. Tiwari R, Hardillo JA, Mehta D, Slotman B, Tobi H, Croonenburg E, et al. Squamous cell carcinoma of maxillary sinus. Head Neck. 2000;22:164-9.

Cite this article as: Sudheer CP, Singh TD. Squamous cell carcinoma of maxillary sinus: a comparison of clinico-radiological staging with preoperative staging. Int J Otorhinolaryngol Head Neck Surg 2018;4:1229-32.